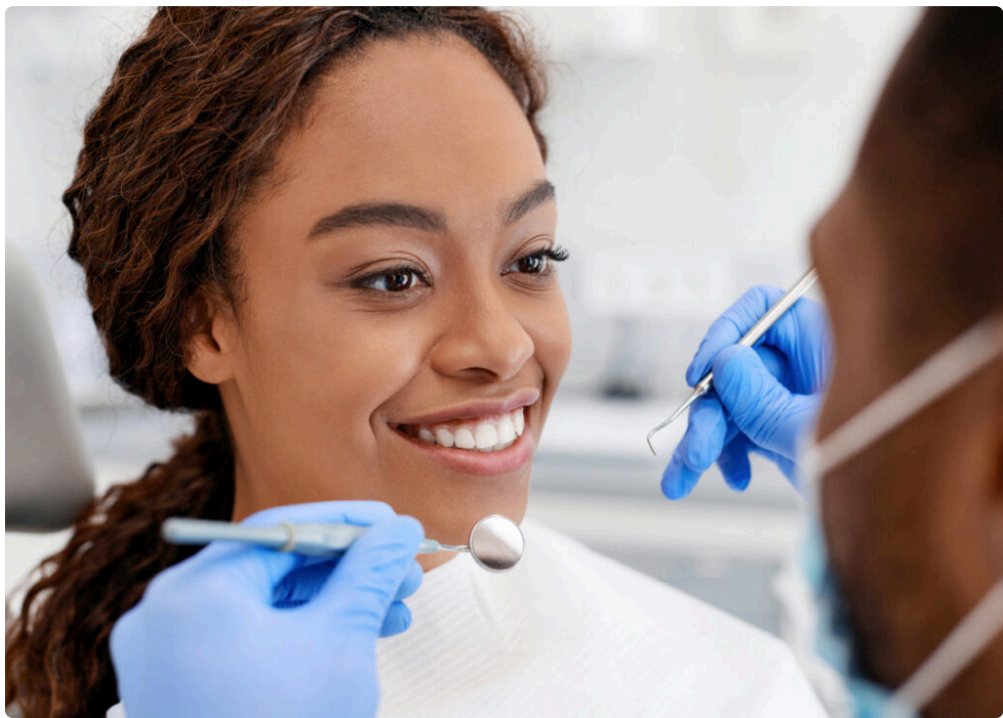






Most dental problems do not appear all at once. They develop in stages, often quietly, and they leave clues long before they cause pain. That is one of the least visible parts of routine dental care, and one of the most important. A general dentist is not simply checking whether you have a cavity today. They are comparing what they see now with what they saw six months ago, two years ago, or even a decade earlier.

That long view matters because mouths change constantly. Fillings wear. Gums shift. Bite patterns evolve. Habits leave marks. Medications reduce saliva. A small area that looked harmless on one visit may deserve treatment on the next because it has changed in shape, depth, texture, or color. The opposite is also true. Something that worries a patient can prove stable over time, which often means it can be monitored conservatively rather than treated aggressively.

Patients usually notice the obvious milestones. A cleaning. A new X-ray. A recommendation for a crown. The more skilled work often happens in the comparison, in the record-keeping, and in the judgment used to decide whether a change is meaningful or merely part of normal variation.

Dentistry is a record of patterns

A healthy mouth is not static. Teeth erupt, drift, wear, and sometimes fracture. Gum tissue can recede slowly. The jaw joints and chewing muscles respond to stress and clenching. Even the look of the oral tissues changes with age, hydration, and medical history. A general dentist tracks oral health by building a pattern from many small data points collected over time.

Think of a routine exam as less like a snapshot and more like adding a new frame to a film reel. One image can show what exists. Several images, spaced over time, reveal direction. Is a tooth wearing faster than expected? Has a filling margin begun to leak? Is a gum pocket stable, or has it deepened by 1 or 2 millimeters since the last periodontal charting? Is a white spot lesion on enamel staying the same, or is it softening and progressing toward a cavity?

Those distinctions affect treatment. A tooth with a tiny crack but no symptoms may only need observation and a night guard recommendation if the pattern suggests grinding. The same tooth, if it shows widening crack lines, increasing sensitivity, or a change in bite response over several visits, may call for a crown before the fracture becomes catastrophic.

This is why a patient who sees the same office regularly often receives more tailored care. Familiarity does not make the dentist complacent. It gives them a baseline.

What your dentist is really comparing from visit to visit

At each appointment, some findings are immediate and obvious. Others only become meaningful when they are measured against earlier records. A general dentist typically tracks changes across several areas at once:

- tooth surfaces, including early decay, worn enamel, cracks, and failing restorations
- gum health, including bleeding, pocket depths, recession, and plaque retention patterns
- bite function, including wear facets, shifting contacts, clenching signs, and jaw tenderness
- soft tissues, including changes in the tongue, cheeks, palate, and floor of the mouth
- imaging findings, such as bone levels, hidden decay, root changes, and old dental work beneath the surface

A patient may come in saying, “Nothing feels different.” Sometimes that is true from their perspective. Yet the chart may show that a pocket around a molar has gone from 3 millimeters to 5, bleeding has increased in one area, and an old silver filling now has a shadow on the X-ray that suggests recurrent decay. None of these changes alone may cause symptoms. Together, they tell a story.

The value of a baseline

The first comprehensive exam with a new dentist often feels more detailed than later routine visits. There is a reason for that. Without a baseline, change is harder to judge.

A proper baseline usually includes a visual exam, periodontal measurements when indicated, diagnostic images, a record of existing restorations, notes about the bite, and a health history that covers medications, chronic conditions, and habits such as tobacco use or teeth grinding. In some offices, photographs are also taken. Those images can be surprisingly useful. A small craze line on a front tooth, a notch near the gumline, or a patch of irritated tissue may be much easier to monitor when there is a clear image from a prior date.

This matters especially for subtle findings. I have seen patients convinced a rough edge on a tooth “just happened last week,” only for earlier photos to show it had been stable for years. I have also seen the reverse, where a patient dismissed a faint line or occasional sensitivity, and the records showed definite progression. Good dentistry lives in that distinction.

Baseline records are also important because people change dentists, move cities, start new medications, become pregnant, develop acid reflux, begin orthodontic treatment, or go through periods of intense stress. Any of those [General dentist](#) can alter the oral environment. The better the starting record, the easier it is to tell whether a new finding is truly new.

X-rays are not just for finding cavities

Many patients associate dental X-rays with one simple question: do I have a cavity? Cavities matter, of course, but imaging serves a broader role in tracking oral health over time.

Bitewing X-rays, commonly taken at routine intervals, help compare the spaces between the back teeth where early decay often begins out of sight. A general dentist is not only asking whether decay is present today. They are looking for whether a faint radiolucent area has become larger, whether a margin under an old filling now looks undermined, and whether bone levels between teeth have remained stable.

Periapical images, when needed, show the full tooth and surrounding bone. These are useful for following root canal treatment, checking a suspicious area at the tip of a root, or evaluating trauma. Panoramic images provide a wider view that can reveal impacted teeth, jaw asymmetries, sinus relationships, and larger patterns that are not obvious during a close-up exam.

Timing matters. More images are not automatically better. The right interval depends on age, decay risk, gum disease history, and symptoms. A patient with low cavity risk and a stable history may need routine bitewings less often than someone with frequent decay, dry mouth, or extensive restorations. Judging that interval well is part of personalized care, not a one-size-fits-all protocol.

Gums reveal change early

Gum disease often advances quietly. That is one reason periodontal charting, though not glamorous, remains essential. A general dentist or hygienist measures the depth of the space between the tooth and gum, checks for bleeding, notes recession, and watches for bone loss patterns on X-rays. Over time, this becomes one of the clearest ways to track oral health.

A single bleeding point does not always mean disease. Maybe the patient missed that area while flossing for a few days. Maybe the tissue is irritated. But repeated bleeding in the same place, paired with deepening pockets or increasing tartar retention, deserves attention. Likewise, recession may develop very slowly from brushing technique, gum thickness, bite forces, or orthodontic movement. The pattern helps separate cosmetic concern from structural risk.

One common misconception is that if gums do not hurt, they must be fine. In practice, some of the worst periodontal cases are painless until the disease is well established. That is why consistency matters. The patient may feel normal. The chart may show gradual deterioration over several years.

There is also a practical side to this tracking. If a certain lower front area accumulates tartar every visit despite decent overall home care, that may reflect crowding, saliva flow, or brushing angle. If a patient always inflames around one crown, the contour of the restoration may be contributing. Monitoring lets the team move from generic advice to specific coaching.

Teeth carry the marks of everyday life

A mouth records habits with remarkable honesty. A general dentist learns to read those signs over time.

Enamel wear on the front teeth can suggest grinding or an edge-to-edge bite. Flattened chewing surfaces may point to clenching. Notches near the gumline can come from aggressive brushing, acidic exposure, bite stress, or a combination of factors. Cracks often appear in heavily restored teeth or in patients who chew ice, clench during sleep, or load one side more than the other.

What matters is not simply seeing wear, but seeing whether it is active. That is where comparison becomes powerful. A stable wear facet in a 60-year-old patient may be no emergency. Similar wear that progresses noticeably over a year in a younger patient with new jaw soreness is a different matter. The treatment might be as simple as a night guard and bite monitoring, or as involved as replacing compromised restorations before they fail.

Acid exposure deserves special mention because it often hides behind ordinary routines. Sports drinks, frequent lemon water, reflux, and even habitually sipping sparkling beverages can soften enamel. The changes are sometimes subtle at first, a smooth, matte appearance, cupping on chewing surfaces, increased sensitivity. A dentist tracking those signs over time can often identify the pattern before severe damage occurs.

Restorations need to be monitored, not just placed

A filling, crown, veneer, implant, or bridge is not a permanent finish line. It becomes part of the mouth's ongoing story.

Well-made restorations can last many years, but they still need surveillance. Margins can open microscopically. Cement can wash out. Porcelain can chip. A root under a crown can develop decay near the edge where plaque accumulates. Implant tissues can become inflamed if hygiene slips or bite forces are excessive. Even dentures tell a story, often about bone resorption, fit changes, and tissue pressure spots.

Experienced dentists know that replacement decisions are rarely based on age alone. A 15-year-old filling may still function beautifully if the margins are sound and the tooth is stable. A much newer restoration may need attention if the bite is off, recurrent decay has developed, or the patient's habits have changed. Comparing photographs, tactile findings, and X-rays over time helps avoid both overtreatment and neglect.

This is one of the quieter ways trust is built. Patients notice when a dentist does not reflexively replace old work just because it is old. They also appreciate when the office catches a small problem before it becomes an expensive one.

Medical history changes the dental picture

Tracking oral health is not limited to the mouth itself. A general dentist also watches how overall health influences dental risk.

Dry mouth is a good example. It can arise from antihistamines, antidepressants, blood pressure medications, cancer therapy, autoimmune disease, or simple age-related medication burden. Saliva protects teeth. When it drops, cavity risk often climbs quickly, especially around the roots and along the margins of existing dental work. A patient who had very few cavities for decades can suddenly develop several within a short span.

Diabetes can affect gum health and healing. Osteoporosis medications may alter treatment planning for extractions or surgery. Pregnancy can intensify gingival inflammation. Sleep disorders can be linked with grinding patterns, mouth breathing, or acid exposure. None of these issues operates in isolation. The dentist's job is to connect them to what is happening clinically.

This is also why health history forms should be updated carefully, not treated as front-desk paperwork to rush through. A "new medication" box may explain a dramatic change in cavity activity. A diagnosis of reflux may clarify accelerating enamel erosion. The records only work if they stay current.

Photos, scans, and other tools that sharpen the comparison

Traditional exams still matter most, but modern tools can make subtle changes easier to track. Intraoral photographs help document cracks, chipped edges, soft tissue lesions, gum recession, and wear patterns. Digital radiographs can improve image storage and side-by-side comparison. In some practices, 3D scans or digital impressions show shifting tooth position, bite changes, or wear in a very visual way.

These tools are most useful when they answer a real question. A photo can help a patient understand why a rough-looking filling margin is being watched instead of replaced today. A scan can show how a night guard patient's wear has stabilized. A series of images can reassure someone that a pigmented spot on the oral tissue has not changed, or prompt referral if it has.

Technology should support judgment, not substitute for it. A skilled general dentist uses tools to refine observation, communicate clearly, and reduce guesswork. The value comes from interpretation.

Why your home habits are easier to read than you think

Patients are often surprised when a dentist can identify behavior patterns from the mouth alone. Yet after years in practice, the patterns become familiar.

Someone who flosses irregularly often shows inflammation in specific contact areas rather than generalized disease. A patient who brushes hard may have clean teeth but notched cervical areas and recession. Mouth breathing can leave tissues dry and irritated, especially in certain zones. Orthodontic retainers can trap plaque if cleaning routines slip. Chewing mainly on one side can create asymmetric wear and tartar buildup.

That does not mean dentists are trying to catch patients out. The point is to tailor prevention. Broad advice like “brush and floss better” rarely changes much. Specific advice does. If the problem is nightly dry mouth, treatment may focus on hydration strategies, saliva substitutes, fluoride support, and medication review with the physician. If the issue is one lower molar area repeatedly trapping food under a crown contact, the solution may involve adjusting or replacing the restoration rather than simply blaming home care.

What changes prompt closer follow-up

Not every new finding needs immediate treatment, but some deserve shorter recall intervals or targeted rechecks. A dentist may recommend earlier follow-up when there is uncertainty, active progression, or elevated risk.

Common reasons include:

- an early cavity that may be reversible if monitored with fluoride and diet changes
- a suspicious crack in a heavily restored tooth that could worsen under chewing stress
- localized gum breakdown that needs reevaluation after improved hygiene or deep cleaning
- a soft tissue area that should be checked again after irritation is removed
- rapid changes linked to dry mouth, new medications, or recent medical treatment

This is where nuance matters. Watchful waiting is not the same as doing nothing. It is structured observation with a purpose. If a lesion is unchanged at the next visit, that can justify continued monitoring. If it has advanced, the earlier recheck may prevent a larger problem.

The patient’s role in creating a useful history

The dentist tracks change best when the patient contributes a reliable timeline. That does not require perfect memory. It means mentioning what has shifted, even if it seems minor. New sensitivity to cold on one side, a filling that catches floss, a jaw that feels tired in the morning, gum bleeding that started after a medication change, or a mouth that suddenly feels dry at night can all sharpen the picture.

It also helps to keep regular recall appointments. A six-month interval is common, but not universal. Some people do well yearly for exams and less frequent X-rays because their risk is low and their history is stable. Others need visits every three or four months due to periodontal disease, heavy tartar buildup, or high decay risk. The right schedule depends on what the records show over time.

Patients sometimes worry that more frequent monitoring means something has gone [General dentist](#) seriously wrong. Often it simply means the dentist sees a pattern early and wants to keep it small. That is usually a good sign of attentiveness, not alarm.

Good tracking supports conservative care

One of the best outcomes of careful monitoring is that it often prevents unnecessary treatment. When a general dentist has years of records, they can distinguish between a harmless variation and a true trend. A stain can remain a stain. A shallow enamel change can be remineralized and watched. A tiny tissue irregularity that has looked identical for years may need nothing more than documentation and periodic review.

At the same time, solid tracking helps justify treatment when treatment really is needed. Patients are more comfortable moving forward with a crown, periodontal therapy, or a filling replacement when they can see the progression, hear the reasoning, and understand that the recommendation is based on change rather than guesswork.

That is the real purpose behind all the notes, measurements, images, and repeated questions at routine visits. Dentistry is not only about repairing damage. It is about noticing direction early enough to steer it.

A good general dentist becomes, over time, the keeper of your oral history. They remember how your gums responded after a deep cleaning, whether that old crown has been stable for years, when that crack first appeared, and how your mouth changed after a new medication or stressful period in life. They are not just treating isolated teeth. They are following a living system, watching for patterns, and using those patterns to protect your health with better timing and better judgment.

That long-term perspective is easy to underestimate when your mouth feels fine. It is often the reason it stays that way.

Smyle Dental Newhall

Address: 23754 Newhall Ave, Santa Clarita, CA 91321

FAQ About General dentist

What does it mean by general dentist?

A general dentist is your primary dental care provider. They focus on the overall prevention, diagnosis, and treatment of your daily oral health needs. Think of them as your primary care doctor, but for your teeth and gums.

What is the difference between a dentist and a general dentist?

A dentist is a broad professional title for any licensed oral healthcare provider, while a general dentist is a specific type of primary care dentist who focuses on routine, preventive, and everyday treatments.

What is the difference between a dentistry practitioner and a dentist?

A dentist is a licensed doctoral-level healthcare professional, whereas a dental practitioner is a broader umbrella term that can include dentists as well as other trained oral health professionals.