

All About Dermatofibroma Many individuals will certainly in fact have multiple dermatofibromas. A medical professional can identify a dermatofibroma visually throughout a physical evaluation. No special screening is called for unless there are concerns that the area in question might be malignant and as a result not a dermatofibroma. Treatment is not essential unless it is triggering pain or is in an area in which it continues to get trauma that causes bleeding or discomfort.

What autoimmune illness causes dermatofibroma?

Multiple dermatofibromas can be connected with a number of systemic conditions including physiologic changes of pregnancy [12], chromosomal abnormalities such as Down syndrome [11], metabolic disturbances such as hypertriglyceridemia [18], hematologic disorders [4, 36], immunodeficiencies such as HIV [5], and ...



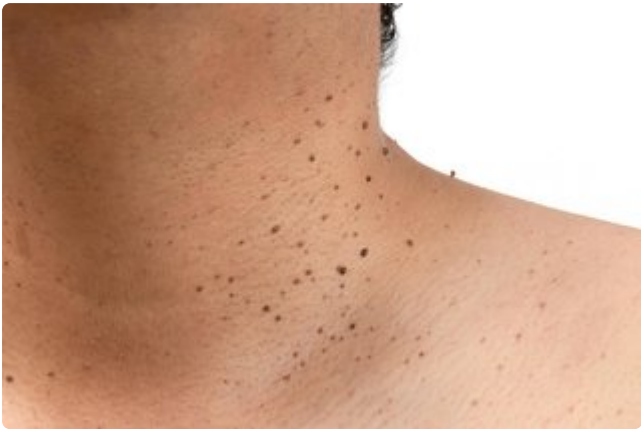

How Doctors Deal With Dermatofibroma

Some tumors consist of histological or medical features of several of these variations. This may cause misdiagnosis in some cases, which might create problem later if the sore is aggressive. These little, intense red spots or bumps on your skin are usually harmless.

- The sores are composed of multiplying fibroblasts.
- Be cautious if a product declares to get rid of multiple different lesion kinds (moles, skin tags, moles, dermatofibromas) with one tube.
- Various other versions include aneurysmal, cellular, hemosiderotic, keloidal, granular cell, and lichenoid types of dermatofibroma.

The sore is removed under neighborhood anaesthetic, and the wound is gathered stitches. For lots of people, the most effective option is no energetic treatment. If the sore is common and not bothering you, leaving it alone avoids the threat of scarring. Dermatofibromas have a rubber-like feel to them and are really felt under the skin. Like the majority of skin abrasions, they impulse or cause mild pain if they are touched or bumped. Given that they are typically located on the legs, they usually hemorrhage when they are shaved over. Contact the expert team at Asheboro Dermatology & Skin Clinic with concerns or problems you have regarding dermatofibroma or various other skin growths. Subsequently, you might opt to have the sore entirely excised. Nonetheless, doctors advise that the long-term mark the surgical procedure leaves behind may look much more visually unpleasant than the dermatofibroma.

Why Does A Dermatofibroma Kind?

The etiology of DF continues to be questioned, with theories varying from responsive processes triggered by neighborhood trauma, such as insect bites, to [Non-Surgical Aesthetic Clinic](#) spontaneous growth. DF normally presents as a hyperkeratotic nodule or plaque, most often on the lower extremities, and can show a large spectrum of scientific looks. Variations such as hemosiderotic, epithelioid, aneurysmal, and cellular DF program distinctive medical and histopathological features that may often imitate deadly lesions. Dermoscopic findings can assist in medical diagnosis, although biopsy is often required for conclusive category. Discrepancies in the literary works persist concerning the pathogenesis and classification of DF, and while DF is usually benign, uncommon cases of spreading DF have been reported. This evaluation aims to give an examination of DF, including its professional manifestations, etiology, subtypes, histological features, and differential diagnoses. Dr. Thomas is a Specialist Skin specialist with specialities as a whole dermatology, skin cancer cells, and advanced dermatologic therapies. He likewise previously held a substantive expert duty at Person's and St Thomas' NHS Foundation Depend on and is part of the Skin Tumour Unit at St John's Institute of Dermatology. You'll be assessed by a Professional Dermatologist, who integrates clinical dermatology expertise with a careful approach to procedural outcomes, specifically for noticeable or cosmetically sensitive locations. Cryotherapy can often squash a lesion or reduce colour, but results vary, and it might not get rid of the deeper coarse part. If you desire one of the most reliable "this is gone" option, excision is generally the gold requirement.



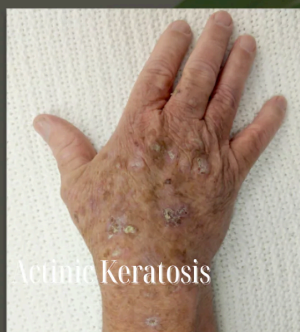

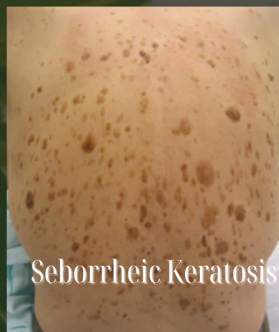

AK
DERMATOLOGY